

ISSN: 2230-9926

Available online at http://www.journalijdr.com



International Journal of Development Research Vol. 08, Issue, 03, pp.19582-19586, March, 2018

ORIGINAL RESEARCH ARTICLE



OPEN ACCESS

INTRAOPERATIVE DIFFICULTIES IN LAPAROSCOPIC CHOLECYSTECTOMY

¹Jaspreet Singh Shergill, ²Sanjeev Sharma, ³Babu Lal Sunkaria and ⁴Ravinder Kaur

¹Associate Professor, Department of Surgery, Govt. Medical College and Hospital, Amritsar, Ravinder Kaur ²M.D.Anaesthesia. H.no:22, St.No:2, Gopal Nagar, Majitha Road, Amritsar

ARTICLE INFO

Article History:

Received 14th December, 2017 Received in revised form 19th January, 2018 Accepted 21st February, 2018 Published online 30th March, 2018

Key Words:

Gall Bladder; Laparoscopic Surgery, Difficult Laparoscopic Cholecystectomy; Calot's Triangle.

ABSTRACT

Introduction: Laparoscopic surgery has certain technical limitations like loss of three-dimensional perception, a relatively limited and fixed view of operative field, indirect contact with intraabdominal structures, and limited tactile feedback during dissection and manipulation of tissues. This makes operation difficult sometimes and leads to conversion to open cholecystectomy. AIM: The aim of the study was to study the intraoperative difficulties in Laparoscopic Cholecystectomy.

Material and methods: This is a retrospective study from 2012-2017, a period of 5 years done in the Department of General Surgery at Government Medical College, Amritsar, Punjab, India. Difficult Laparoscopic Cholecystectomy was defined in those procedures which exceeded 90 minutes in duration and or converted to open procedure. Per operative difficulties were classified and studied in the following steps : 1) Creation of the pneumoperitoneum; 2) Separation of all adhesions; 3) Skeletonization, ligation and division of cystic artery and cystic duct; 4) Excision of Gall Bladder from the gall bladder fossa of the liver bed; 5) Extraction of Gall Bladder. RESULT: 200 patients who underwent Laparoscopic Cholecystectomy in the hospital from 2012to 2017 were included in this study. Out of 200 laparoscopic cholecystectomy (LC) 130 (65%) were easy and 70 (35%) were difficult. Out of these 70 difficult cases 12 (6%) required conversion to open cholecystectomy. The conversion rate was higher in the age group of > 60 years. The maximum difficulty occurred while separating the adhesions 75.71% out of 70 cases. Maximum difficulty while performing this step of LC was found in patients with Previous Abdominal Surgery 8 (50%). Maximum number of adhesions and difficulty separating them was seen in patients with acute cholecystitis 22 (41.50%). Out of 70 difficult cases there were 39 (55.71%) cases in which skeletonization, ligation and division of cystic artery and duct was difficult. Maximum difficulty in this step of LC was seen in patients with abnormal callot's anatomy 20 (51.28 %). Maximum conversion rate was seen with patients having abnormal callot's anatomy 35%.

Conclusions: Previous abdominal surgery, intrahepatic gallbladder, multiple large calculi, very thick walled gallbladder, acute cholecystitis and abnormal callot's anatomy are the difficult factors to operate upon and increases the operating time. Acute cholecystitis and abnormal callot's anatomy are the two conditions in which the conversion rate is higher.

Copyright © 2018, Jaspreet Singh Shergill. This is an open access article distributed under the Creative Commons Attribution License, which permits unrestricted use, distribution, and reproduction in any medium, provided the original work is properly cited.

Citation: Jaspreet Singh Shergill, Sanjeev Sharma and Babu Lal Sunkaria, 2018. "Intraoperative difficulties in laparoscopic cholecystectomy", International Journal of Development Research, 8, (03), 19582-19586.

INTRODUCTION

The first laparoscopic cholecystectomy (LC) using keyhole approach was done by Professor Mouret of Lyon, France in 1987, when he was completing a gynaecologic laparoscopy on a woman also suffering from symptomatic gall stones, he removed it laparoscopically instead of opening up.

*Corresponding author: Ravinder Kaur,

M.D.Anaesthesia. H.no:22, St.No:2, Gopal Nagar, Majitha Road, Amritsar.

Dr. Eddie Reddick reported 100 cases of laparoscopic cholecystectomy in 1989. The classical four port technique of LC as described by Reddick became the most widely adopted technique. LC was considered by most to be at its zenith since its inception in the early 1990s and is also now done by 2 and 3 ports. When LC was started, only simple gall stone disease was considered as indication. With increasing expertise and introduction of newer instruments, acute cholecystitis has also become one of the indications for LC. Now any type of calculus cholecystitis can be managed by laparoscopic method.

The skill of the surgeon, experience in laparoscopic techniques and thorough knowledge of the risk factors are important for laparoscopic management of gall stone disease in difficult situation without increasing the morbidity. (Hunter and Trus, 1997) Laparoscopic surgery has certain technical limitations like loss of three- dimensional perception, a relatively limited and fixed view of operative field, indirect contact with intraabdominal structures, and limited tactile feedback during dissection and manipulation of tissues. This makes operation difficult sometimes and leads to conversion to open cholecystectomy. The definition of "difficult laparoscopic cholecystectomy (LC)" is inconsistent. The term difficult cholecystectomy refers to multiple technical intra-operative difficulties that increases the risk complications and significantly prolongs operation time. (Capizzi et al., 2003; Palanivelu, 2002)

Aim

The aim of the study was to study the intraoperative difficulties in LC.

MATERIALS AND METHODS

This retrospective study included patients admitted from 2012-2017 (5 Years) in the Department of General Surgery at Government Medical College Amritsar, Punjab, India. All the patients who underwent LC presenting in the hospital were included in this study. A sample size of 200 was included in the study. Exclusion criteria includes preoperatively proven gall bladder malignancy, refractory coagulopathy, severe cardio-pulmonary disease, as these patients cannot tolerate CO2pneumoperitoneum and patients unfit for general anaesthesia due to any other reason. Total duration of surgery from the insertion of veress needle to the closure of port site and conversion to open cholecystectomy, if any and the cause of conversion were also studied. Surgeons with experience of more than 100 laparoscopic cholecystectomies did all the surgeries in this study. Difficult LC was defined in those procedures which exceeded 90 minutes in duration and or converted to open procedure.

Per operative difficulties were classified and studied in the following steps

- Creation of the pneumoperitoneum;
- Separation of all adhesions;
- Skeletonization, ligation and divisionof cystic artery and cystic duct;
- Excision of gall bladder (GB) from thegall bladder fossa of the liver bed;
- Extraction of GB.
- Overlapping of these intra operative difficulties were recorded and considered while doing the statistical analysis. The data collected was represented in the form of bar diagram and pie diagrams. The results have been analyzed by using unpaired t-test.

RESULTS

Out of 200 LC, 130 (65%) were easy and 70 (35%) were considered as difficult. Out of these 70 difficult cases 12 (6%) required conversion to open cholecystectomy.

 Table 1. Duration of Surgery (n=200)

Time (mins)	n (%)	Male	Female
< 30	0	0	0
31 - 60	60 (30%)	14	46
61 - 90	70 (35%)	19	51
> 91	58 (29%)	20	38
Conversions	12 (6%)	4	8
Surgery (n=200)			

Table 2. Laparoscopic cholecystectomy group (n=200)

Time	n	Percentage
Difficult as per timing	58	29%
Conversion	12	6%
Easy	130	65%

All those cases which were converted from laparoscopic to open cholecystectomy were included in the difficult laparoscopic entity irrespective of the timing of conversion (Table 1,2). The conversion was also seen highest in the age group of > 60 years. In females i.e3 cases (1.5%) and among males the conversion was seen highest in age group of 51-60 yearsi.e 2 cases(1%).

 Table 3. Distribution of difficulty according to creation of pneumoperitonium

Creation of pneumoperitoneum	n	Percentage
Previous abdominal surgery	8	50%
Diffuse peritonitis	1	6.25%
Cholecystitis	0	0
Pancreatitis	0	0
Obesity	7	43.75%

Out of 70 difficult cases *pneumoperitoneum creation* was found to be difficult in 16 (22.85%) cases. Maximum difficulty while performing this step of LC was found in patients with Previous Abdominal Surgery 8 (50%) (Table 3).

 Table 4. Distribution of difficulty according to separation of all adhesion (n=53)

Separation of all adhesion	n	Percentage
Acute cholecystitis	22	41.50%
Acute pancreatitis	4	7.54%
Post ERCP cholangitis	12	22.64%
Cirrhotic liver	6	11.32%
Previous abdominal surgery	9	16.98%

There were 53 (75.71%) patients who had difficulty in separating adhesions (Fig. 2). Maximum number of adhesions and difficulty separating them was seen in patients with acute cholecystitis 22 (41.50%)

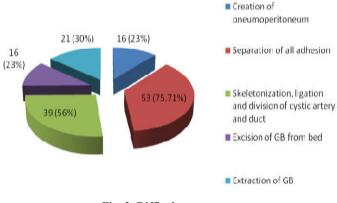

Fig. 2. Difficult spectrum

(Table 4). Out of 70 difficult cases there were 39 (55.71%) cases in which *skeletonization, ligation and division of cystic artery andduct* was difficult. Maximum difficulty in this step of LC was seen in patients with abnormal callot's anatomy 20 (51.28 %) (Table 5).

 Table 5. Distribution of difficulty according to Skeletonization,
 ligation & division of cystic artery & duct (n=39)

Skeletonization, ligation & division of cystic artery & duct	N	Percentage
Short & wide cystic duct	16	41.02%
Anomalous Vessel	3	7.69%
Abnormal Callot's triangle anatomy	20	51.28%

Table 6. Difficulty according to excision of GB from bed (n=16)

Excision of GB from bed	Ν	Percentage
Small & contracted GB	7	43.75
Intrahepatic GB	9	56.25
Empyema GB	0	0

There were 16 (22.85%) patients in which, GB dissection from liver was difficult (Table 6). Maximum difficulty was encountered in this step of LC was due to Intrahepatic GB 9 (56.25%).

 Table 7. Distribution of difficulty according to extraction of GB (n=21)

Extraction of GB	n	Percentage
Large & distended GB	6	28.57%
Very thick walled rigid GB	7	33.33%
Multiple calculi	8	38.09%

Out of 70 difficult cases there were 21 (30%) patients in which *extraction of GB from anterior abdominal wall* was difficult. Maximum difficulty in this particular step of LC was seen in stone packed gallbladders 8 (38.09%) (Table 7).

Table 8. Different causes of difficult LC which had conversion (n=12)

Causes	Conversions	
	n	Percentage
Acute cholecystitis	7	58.33%
Acute pancreatitis	1	8.33%
Post ERCP cholangitis	3	25%
Abnormal Callot's	7	58.33%
Short and wide cystic duct	1	8.33%
Cirrhotic liver	1	8.33%
Small and contracted GB	2	16.66%

Out of 70 difficult LC maximum conversion to open cholecystectomy ratewas seen in patients with acute cholecystitis and abnormal Callot's anatomy 58.33% each (Table 8).

Table 9. Conversion rate with individual causes

Different causes of difficult LC	Ν	Conversions	
		Ν	Percentage
Acute cholecystitis	22	7	31.8%
Acute pancreatitis	4	1	25%
Post ERCP cholangitis	12	3	25%
Abnormal Callot's Anatomy	20	7	35%
Short and wide cystic Duct	16	1	6.25%
Cirrhotic liver	6	1	16.66%
Small and contracted GB	7	2	28.57%

Studying the conversions from point of view of individual causes, in difficult LC group, we noted maximum conversion rate in patients having abnormal callot's anatomy 7 from 20 patients (35%) (Table 9). Mean operating time of 58 difficult cases which were not converted to open procedure was 111.48 ± 16.96 minutes. Significant factors which increased the operating time were; previous abdominal surgery, intrahepatic gallbladder, multiple large calculi, very thick walled gallbladder, (Table 10).

Table 10. Factors associated with operating time

Factors	Operating time	P value
	$(\text{mean} \pm \text{SD})$	
Previous abdominal surgery	100.45 ± 17.67	< 0.05
Acute cholecystitis	112.33±14.37	> 0.05
Pancreatitis	108.33 ± 10.40	> 0.05
Obesity	110±13.78	> 0.05
Post ERCP cholangitis	108.33±29.33	> 0.05
Cirrhotic liver	111.2±17.16	> 0.05
Short and wide cystic duct	107.33±10.4	> 0.05
Anomalous vessels	87.85±27.66	< 0.05
Abnormal callot's	103±17.6	> 0.05
Intrahepatic GB	120.55±24.42	< 0.05
Small and contracted GB	109±11.4	> 0.05
Large and distended GB	97.28±6.1	< 0.05
Very thick wall GB	120±28.50	< 0.05
Multiple Large calculi	104.5±21.6	< 0.05
Empyema GB	86.25±28.39	> 0.05

DISCUSSION

Creation of pneumoperitoneum is the first step of laparoscopic cholecystectomy and various difficulties can be seen at this step. In our study after analyzing the available literature we have found out the conditions which can make this step of LC difficult. Out of 200 patients, there were 16 patients who were anticipated to have difficulty in creating a pneumoperitoneum. In this maximum anticipation was for the patients who had previous abdominal surgeries 8 (50%) and who were obese 7 (43.5%). According to Underwood et al, intra abdominal adhesions secondary to previous upper abdominal surgery can tether underlying viscera consequently increases the risk of hollow organ injury during creation of pneumoperitoneum by veress needle and during placement of laparoscopic trocars (Hussien et al., 2002). A prospective study by M. Hussein et al (Rattner et al., 1993) in obese patients undergoing laparoscopic cholecystectomy stated that only technical problem that necessitated conversion to operation was failure to establish a pneumoperitoneum.

Once a pneumoperitoneum was established, each operation followed lines similar to LC in normal-size patients. Patients with acute cholecystitis have oedema, hypervascularity, venous engorgement and gallbladder distension. Within 72 hours of symptoms the tissue planes are oedematous and inflamed but are easier to dissect, having no adhesions at all. But after 72 hours, the tissue becomes more friable and becomes dangerous and risky to dissect. Increased gall bladder wall thickness is related to the inflammation and fibrosis that follows attacks of cholecystitis and thus may reflect difficulty in delineation of the anatomy during surgery. Problems with acute biliary pancreatitis are extensive adhesions, visual road block due to inflammatory phlegmon in the region of head of pancreas, highly oedematous cystic pedicle and hepatoduodenal ligament, and presence of ascitic fluid. Prior acute pancreatitis results in scarred and fibrosed gall bladder

and in dense fibrotic adhesions that renders laparoscopic dissection difficult. (Nachani and Supe, 2005; Anand et al., 2007) In our study out of 200 patients who underwent laparoscopic cholecystectomy 22 (11%) patients presented with acute cholecystitis after 72 hrs of onset of symptoms. Out of 70 difficult cases, there were 54 (77.14%) patients who had difficulty in separating adhesions. Maximum number of adhesions and difficulty separating them was seen in patients with acute cholecystitis 22 (40.74%). Out of 70 difficult cases, there were 4 (7.4%) patients who had difficulty in separating adhesions due to pancreatitis. Out of 70 difficult cases there were 39 (55.71%) cases in which skeletonization, ligation and division of cystic artery and duct was difficult. Maximum difficulty in this step of LC was seen in patients with abnormal callot's anatomy 20 (51.28 %). In a study conducted by Ajay Anand et al (8) they found 17.61% patients in their study group who had wide cystic duct. K. Toress et al (9) in their study found that 37.6% patients had an atypical course of cystic artery. A randomised trial of laparoscopic versus open cholecystectomy for acute and gangrenous cholecystitis by Kiviluoto reported 16% patients in the LC group requiring conversion and in most cases because severe inflammation distorting the anatomy of Callot's triangle (Lal et al., 2002). PawanLal et al (Khanna, 2011) in their study of 73 patients found that 11 patients (15.07%) with contracted gallbladders, 8 laparoscopic cholecystectomies were surgically difficult, and 5 were converted to the open procedure. Patients with a small contracted gall bladder or a trabeculated gall bladder due to heavy stone load and multiple criss cross strictures in the gall bladder lumen, are also candidates at risk where the surgeon would have difficulty in holding the gall bladder (Malik et al., 2007). In our study there were 7 (3.5%) cases that had small and contracted GB and 9 (4.5%) cases that had intrahepatic GB, all of these cases were difficult to operate upon.

There were 4 (2%) cases who had empyema GB but were easy to detach from the liver bed. A gall bladder may be congenitally partially or completely embedded in the liver parenchyma or may become buried due to recurrent episodes of inflammation. The problem relating to this abnormality is an inability to grasp the fundus of the gall bladder and an absence of avascular plane of dissection between the gall bladder and liver parenchyma, which makes it technically a challenging task (Malik et al., 2007). Malik et al (13) on LC in empyema Gall bladder found that the difficulty level in performing surgery is not as high as stated in literature if the surgery is done by experienced surgeons; they successfully completed LC in 80.59% of patients with empyema GB. Thick gall bladder along with large stones can be difficult to remove, thereby preventing its excision hence fascial incision is extended to facilitate its removal (Palanivelu, 2005). Out of 70 difficult cases there were 21 (30%) patients in which extraction of GB from anterior abdominal wall was difficult. Maximum difficulty in this particular step of LC was seen in stone packed gallbladders 8 (38.09%). Out of 70 difficult LC maximum conversion to open cholecystectomy was seen in patients with acute cholecystitis and abnormal callot's anatomy 31.8% each. Maximum conversion was seen in patients who presented after 72 hrs of attack of cholecystitis. There were 7 cases of acute cholecystitis in which conversion took place. Out of these 7 cases 4 cases also had abnormal anatomy at callot's, in one patient there was small and contracted GB in addition to abnormal callot's, 1 patient had history of post ERCP cholangitis and 1 had billiary pancreatitis associated with cholecystitis.

The reason for conversion was dense adhesions around the gallbladder and in callot's triangle which made dissection extremely difficult and completely hampering the proceedings. Significant factors which increased the operating time were: previous abdominal surgery, intrahepatic gallbladder, multiple large calculi, and very thick walled gallbladder. In all of these cases the *P* value was < 0.05. Two other factors which came out to be significant were anomalous vessels and large and distended gallbladder. But these two factors did not increased the operating time individually. Small sample size made anomalous vessels significant and patients having large and distended gallbladder were not time consuming to extract them from the abdominal wall. But two factors acute cholecystitis and abnormal callot's anatomy are above all of them and did not come out to be significant. The reason can be explained as maximum numbers of cases were converted to open cholecystectomy because of acute cholecystitis and abnormal callot's anatomy and the mean operating time was also high in both the groups which were almost equal to the mean operating time of the difficult cases.

Conclusion

We conclude that previous abdominal surgery, intrahepatic gallbladder, multiple large calculi, very thick walled gallbladder, acute cholecystitis and abnormal Callot's anatomy are the difficult factors to operate upon and increases the operating time. Acute cholecystitis and abnormal callot's anatomy are the two conditions in which the conversion rate is higher.

Conflict of interests: Authors have no conflict of interests to declare.

REFERENCES

- Anand, A., Pathania, B.S. and Singh, G. 2007. Conversion in laparoscopic cholecystectomy: an evaluation study J MedEduc, 9: 171-174.
- Capizzi, F.D., Brulati, F.M., Boschi, S., *et al.*, 2003. Conversion rate in laparoscopic cholecystectomy evaluation from 1993 and current state. Journal of Laparoscopic and Advanced Surgical Technique, 13(2): 7-13.
- http://www.iages.org.in/media/files/chapter10. pdf. Aug 10.
- Hunter, J.G. and Trus, T. 1997. Laparoscopic cholecystectomy. In: Nyhus LM, Baker RJ, Fisher JE editors. Mastery of surgery. 3rd ed. Boston: Little brown and company; p. 1098.
- Hussien, M., Appadurai, IR. and Delicata, RJ. 2002. Laparoscopic cholecystectomy in the grossly obese: 4 years experience and review of literature. *HPB Oxford*. 4(4): 157-161.
- Khanna, S. 2011. How to predict difficult laparoscopic cholecystectomy and when to convert. (available online at
- Kiviluoto, T., Sinen, J. and Lwkkanen, P. 1998. Randomized trial of laparoscopic versus open cholecystectomy for acute and gangrenous cholecystitis. The Lancet. 351: 321-325.
- Lal, P., Agarwal, PN. and Malik, VK. 2002. A difficult laparoscopic cholecystectomy that requires conversion to open procedure can be predicted by preoperative USG. JSLS., 6(1): 59-63.
- LH, Fong Y editors. Surgery of liver and biliary tract. 3rd ed. London: W.B. Saunders Company Ltd; p. 709-712.

- Malik, A., Laghari, A.A., Altaf, K., *et al.*, 2007. Laparoscopic cholecystectomy in empyema of gall bladder: An experience at Liaquat University Hospital, Jamshoro, Pakistan. *J Minim Access Surg*, 3(2): 52-56.
- Nachani, J. and Supe, A. 2005. Pre operative prediction of difficult laparoscopic cholecystectomy using clinical and ultrasonographic parameters. *Indian J Gastroenterol*, 24: 16-18.
- Palanivelu, C. 2002. Difficult Laparoscopic Cholecystectomy. In: Parthasarathi R, editor. Art of Laparoscopic Surgery. Textbook and Atlas. 1st ed. India: Jaya Publications; 2005. p. 607-634.
- Underwood, R.A, Soper, N.J. Laparoscopic cholecystectomy and choledocholithotomy. In: Blumgart
- Rattner, D.W., Ferguson, C. and Warshal, A.L. 1993. Factors associated with successful laparoscopic cholecystectomy for acute cholecystitis. *Ann Surg*, 217(3): 233-236.
- Torres, K.A., Golonka, C.A. 2005. The course of the cystic artery during laparoscopic cholecystectomy. *Folia Morphol.* 68(3): 140-143.
