

ISSN: 2230-9926

Available online at http://www.journalijdr.com



International Journal of Development Research Vol. 6, Issue, 02, pp. 6688-6689, February, 2016

Case Report

ACUTE ABDOMEN PRESENTATION OF TORSION OF FALLOPIAN TUBE AND THE FIMBRIAL CYST IN 15 YEAR OLD PATIENT

*Muhammad A. Albahadili and Ammar S. Alatbee

General Surgery Department, Aziziyah hospital, Aziziyah, Wasit, Iraq

ARTICLE INFO

Article History: Received 17th November, 2015

Received in revised form 21st December, 2015 Accepted 14th January, 2016 Published online 17th February, 2016

Key Words:

Acute abdomen, Fallopian tube torsion, Fimbrial cyst, Fallopian tube cyst.

ABSTRACT

Pain, tenderness and rebound tenderness in right iliac fossa in 15 years old is extremely difficult to diagnoses of Fallopian tube&fimbrial cyst torsion especially the incidence is about 1 in 1500000 women in age between 21 and 40 years. This case emphasize the need to include tubal torsion in the differential diagnosis of acute appendicitis even in patients with an unremarkable gynecologic/obstetric history.

Copyright © 2016 Muhammad Albahadili and Ammar Alatbee. This is an open access article distributed under the Creative Commons Attribution License, which permits unrestricted use, distribution, and reproduction in any medium, provided the original work is properly cited.

INTRODUCTION

Torsion of the fallopian tube without ovarian torsion is a rare cause of lower abdominal pain in reproductive-age women with an incidence of 1 in 1.5 million women (Hansen, 1970). The age range is from 21-40 years (Phupong, 2001). Torsion of the fallopian tube and the fimbrial cyst is not only an exceptional event but a significant cause of sudden and severe lower abdominal pain in females that is difficult to diagnose before intervention (Kaido *et al.*, 2009; Thakore, 2012; Masroor and Khan, 2008; Pinkert *et al.*, 2006; Shukla, 2004; Puri *et al.*, 2003 Rizk, 2002). The condition is frequently misdiagnosed with acute appendicitis or ovarian torsion. Our case was 15 year old and misdiagnoses as acute appendicitis.

CASE REPORT

15 year old female presented with right iliac fossa pain for 30 hours duration, continuous, gradual increase in intensity associated with anorexia and vomiting on examination pulse rate was 95 per minute, afebrile, tenderness and rebound tenderness in right iliac fossa, ultrasonic examination was negative, white blood cell count was 16500, the diagnosis was acute appendicitis.

*Corresponding author: Muhammad A. Albahadili General Surgery Department, Aziziyah hospital, Aziziyah, Wasit, Iraq After preparation of patient, laparotomy done, through gridiron incision heamopretonium was found which need to extend the incision down (Rutherford Morison incision), we found twisted haemorrhagic mass in the right Fallopian tube (figure 1), excision the mass preserving the right ovary. Bisected the mass we found clear fluid i. e. It was twisted cystic lesion in Fallopian tube send for histopathologic study.

DISCUSSION

Various theories have been postulated to explain the cause of Fallopian tube torsion. A survey of 201 cases of fallopian tube torsion by Regad (1933) found a normal appearance in only 24%. Causes of fallopian tube torsion include anatomic abnormalities including long mesosalpinx, tubal abnormalities, hydrosalpinx and hydatids of morgagni. Physiologic abnormalities include peristalsis or hyper mobility of the tube and tubal spasm from drugs (Masroor and Khan, 2008). The diagnosis of isolated torsion of a fallopian tube is particularly difficult and is often delayed because of its rarity. Torsion of fallopian tube together with fimbrial cyst is a very rare coexistent lesion in the same patient. It is seen in adults and its occurrence in an adolescent virgin girl is seen occasionally (Thakore, 2012; Masroor and Khan, 2008). Preoperative diagnosis is not possible as it has no pathognomic symptoms, clinical findings on physical examination and any particular laboratory or imaging diagnostic characteristics.

International Journal of DEVELOPMENT RESEARCH

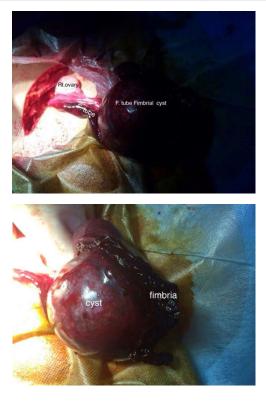

Figure 1. Twisted Fallopian tube-fimbrial cyst

Torsion of fallopian tube in association with fimbrial cyst should be considered presenting with acute pelvic pain even if the ultrasound shows simple cyst, Acute severe lower abdominal pain is always present and often in the per ovulatory period probably because of pelvic congestion and increased tubal motility at mid cycle. The twisted fimbrial cyst was diagnosed only at laparotomy, the diagnosis was acute appendicitis. This is consistent with the findings of others who reported that in only one of their 15 patients was a paraovarian or paratubal cyst suggested before surgery (Barloon et al., 1996). Treatment for Fallopian tube cyst torsion includes laparotomic or laparoscopic detorsion plus salpingotomy, salpingostomy, or salpingectomy depending on when the torsion is discovered, the viability of the tube and whether the patient is systemically compromised. Fixation of the tube may also be done to reduce the risk of further torsion events (Masroor and Khan, 2008; Gross et al., 2005; Benkaddour et al., 2009).

Conclusion

This case emphasize the need to include tubal torsion in the differential diagnosis of acute appendicitis even in patients with an unremarkable gynecologic/obstetric history.

REFERENCE

- Barloon, T. J., Brown, B. P., Abu-Yusuf, M. M., Warnock, N. G. 1996. Paraovarian and paratubal cysts: preoperative diagnosis using transabdominal and transvaginal sonography. *J Clin Ultrasound*, 24:117-22.
- Benkaddour, Y., Bennani, R., Aboulfalah, A. and Abbassi, H. 2009. Uncommon Cause of Acute Pelvic Pain: Isolated Torsion of Hydrosalpinx. *African Journal of Reproductive Health*, 13:4:147-150
- Gross, M., Blumstein, S. L. and Chow, L. C. 2005. Isolated Fallopian Tube Torsion: A Rare Twist on a Common Theme. *American Journal of Radiology*, 185:1590-1592
- Hansen, O. H. 1970. Isolated torsion of the Fallopian tube. Acta Obstet Gynecol Scand 1970; 49:3-6.
- Kaido, Y., Kikuchi, A., Kanasugi, T., Fukushima, A., Sugiyama, T. 2013. Acute abdomen due to ovarian congestion: a fallopian tube accompanied by a paratubal cyst, coiling tightly round the ovary. J ObstetGynaecol Res., 39:402-5.
- Masroor, I., Khan, N. 2008. Torsion of fallopian tube, fimbrial cyst. J Pak Med Assoc., 58:571-3.
- Phupong, V., Intharasakda, P. 2001. Twisted fallopian tube in pregnancy: A case report. BMC Pregnancy and childbirth, 1:5.
- Pinkert, M., Klein, Z., Tepper, R., Beyth, Y. 2006. Hydrosalpinx with adnexal torsion in an adolescent virgin patient--A diagnostic dilemma: case report and review of the literature. *J PediatrAdolescGynecol*, 19:297-9.
- Puri, M., Jain, K., Negi, R. 2003. Torsion of para-ovarian cyst: a cause of acute abdomen. *Indian J Med Sci.*, 57:361-2.
- Regad, J. 1933. Etude anatomo-pathologique de la torsion des trompetsuterines. Gynaecol Obstet, 27:519-3.
- Rizk, D. E., Lakshminarasimha, B., Joshi, S. 2002. Torsion of the fallopian tube in an adolescent female: a case report. J Pediatr Adolesc Gynecol., 15:159-61.
- Shukla, R. 2004. Isolated torsion of the hydrosalpinx: a rare presentation. *Br J Radiol.*, 77 (921):784-6.
- Thakore, S. S., Chun, M. J., Fitzpatrick, K. 2012. Recurrent ovarian torsion due to paratubal cysts in an adolescent female. *J PediatrAdolescGynecol*, 25):e85-7.
