

ISSN: 2230-9926

# International Journal of **DEVELOPMENT RESEARCH**



International Journal of Development Research Vol. 6, Issue, 02, pp. 6724-6726, February, 2016

## Full Length Research Article

## CALCIFYING EPITHELIAL ODONTOGENIC TUMOR-UNUSUAL OCCURENCE IN ANTERIOR MAXILLA: A CASE REPORT

\*Dr. Garima Srivastava, Dr Garima Srivastava, Dr Rucha Varu, Dr Yadavendra, Dr Shilpi Singh, Dr mohit Wadhwan and Dr Vivek Gupta

Oral Pathology and Microbiology, Pune, India

#### ARTICLE INFO

#### Article History:

Received 26th November, 2015 Received in revised form 22<sup>nd</sup> December, 2015 Accepted 30th January, 2016 Published online 17th February, 2016

#### Key Words:

Calcifying epithelial odontogenic tumor, Anterior maxilla, Liesegang rings.

#### **ABSTRACT**

The calcifying epithelial odontogenic tumor (CEOT) is a rare benign odontogenic neoplasm epithelial in origin that accounts for approximately 1% of all odontogenic tumors. Epithelial cells of Pindborg tumour arise from remnants of the cells in the stratum intermedium layer of the enamel organ in tooth development. It mostly occurs in the mandibular posterior region of jaw. The occurrence of this tumour in the anterior maxilla (an uncommon site) makes it rarer. Although the present case was asymptomatic, root resorption, swelling and displacement of adjacent teeth necessitated its surgical removal. The lesion was surgically enucleated and histopathological examination confirmed calcifying epithelial odontogenic tumour, showing abundant calcifications in the form of Liesegang rings

Copyright © 2016 Dr. Garima Srivastava. This is an open access article distributed under the Creative Commons Attribution License, which permits unrestricted use, distribution, and reproduction in any medium, provided the original work is properly cited.

#### INTRODUCTION

Nearly 200 cases of calcifying epithelial odontogenic tumor (CEOT) have been reported in the literature (Bouckaert et al., 2000) since Pindborg described it as a separate pathologic entity in 1955 (Philipsen et al., 2000). The eponym Pindborg Tumor was first introduced to the literature in 1967 to describe this interesting and unique odontogenic tumor (Kaplan et al., 2001 and Houston et al., 1997). World Health Organization in 1992 classified it as a benign odontogenic tumour, which is exclusively epithelial in its tissue of origin. The differential diagnosis for CEOT should include adenomatoid odontogenic tumour (AOT), calcifying odontogenic cyst ameloblastic fibro odentoma (AFO) and odontoma. It is a locally aggressive but slow growing neoplasm that occurs as intraosseous (96%) and extraosseous (4%) variants (Franklin and 1976; Goode et al., 2004 and Reichart et al., 2004). The histogenesis of this tumour remains elusive. They tend to occur over a wide age range but usually predominate in the 3rd to 6th decades of life with almost equal sex predilection. The intraosseous CEOT are found primarily in the mandible (mandible: maxilla ratio 2:1), especially in the premolar and molar regions.

Around 53% of these tumours are associated with unerupted teeth, most common being the mandibular molars. The extraosseous variant exhibits preponderance to the anterior gingival regions (Neville et al., 2001; Houston and Fowler, 1997). The incidence rate of calcifying epithelial odontogenic tumor is 0.4 - 1% of total odontogenic tumor from which less than 8% occurs in anterior maxillary region. CEOT are slow growing, expansible, painless masses that cause expansion of the cortical plates but occasionally patients may report with pain, epitasis, nasal stuffiness etc.

The extraosseous variant usually presents as a nodular Radiographically, they demonstrate irregular unilocular or multilocular radiolucency containing radiopaque masses of varying sizes and opacity. If an unerupted tooth is associated with the tumour, the radiopacities tend to cluster near the tooth crown (Neville et al., 2001; Houston and Fowler, 1997). The intraosseous variant is often easily enucleated and varies in size from 1 to 4 cm in diameter. The mass is usually greyish white in colour, bisection of which reveals multiple calcified particles which produce a crunching sound on cutting. The tumour may be solid or contain minute cystic spaces with the associated unerupted tooth being present within the tumour mass (Goode et al., 2004; Neville et al., 2001).

#### Case Report

A 60-year-old male reported with a swelling in upper left front region of jaw since 5-6 month. Clinical examination revealed it a painless, firm gingival swelling in the left anterior region of maxilla measuring  $8\times 10$  cmswhich was progressively increasing in size (Figure 1).

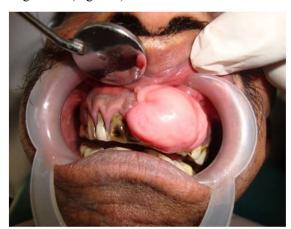

Figure 1.

The intra oral periapical radiograph revelled thinning of buccal and lingual cortical bony plates (Figure 2). Based on history, clinical examination and radiographical diagnosis a provisional diagnosis of calcifying epithelial odontogenic tumour (CEOT), adenomatoid odontogenic tumour (AOT), calcifying odontogenic cyst (COC), ameloblastic fibro odentoma (AFO) and odontoma was made. Routine laboratory parameters were normal hence incisional biopsy was taken measuring 3x2x2 cms (Figure 3).



Figure 2.

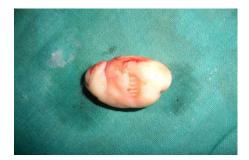

Figure 3

The microscopicexamination revealed an epithelial neoplasm composed of sheets and nests of polyhedral epithelial cells with an abundant eosinophilic, granular cytoplasm. Cellular outlines were distinct and intercellular bridges were noted. Considerable nuclear polymorphism was a frequent finding. Extracellular amyloid-like substance and calcified concentric deposits known as Liesegang rings were also identified (Figure 4).

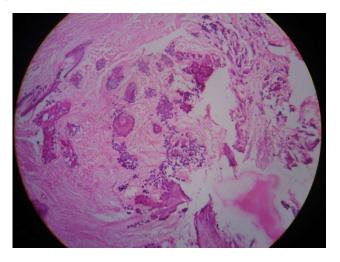

Figure 4.

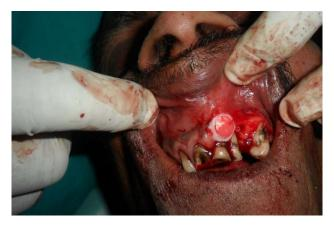

Figure 5.

The treatment plan was dependent on multiple factors such as size and location of neoplasm, general condition of patient and operator skill. Small, intrabony mandibular lesions with welldefined borders are treated by simple enucleation or curettage followed by judicious removal of a thin layer of bone adjacent to the tumour. Large tumours require aggressive approach by resection, hemimandibulectomy segmental hemimaxillectomy, which cause bone discontinuity requiring reconstruction procedures such as grafting or distraction of 10-20% osteogenesis. Recurrence rate following conservative treatment is reported. Malignant transformation and metastasis is rare. The treatment of choice in this case was total enucleation of the lesion with a follow up of 1 year (Figure 5). The gross examination of the surgical resection revealed a cystic cavity filled with blood, focal areas of yellowish vegetations and extra-osseous tumoral mass, surrounded by a myxomatous capsule. During specimen bisection, calcified particles were frequently observed producing a crunching sound while cutting. The patient has

remained asymptomatic and experienced no recurrence during the 1 year post operative period .Thus the post operative period was uneventful.

### **DISCUSSION**

The literature reports 67 cases of CEOT in maxillary region only 13% of the patients complained of pain or discomfort (Kaplan et al., 2001). When located in the maxilla, patients may sometimes complain of nasal stuffiness, epistaxis and headache (Goode et al., 2004; and Cheng et al., 2002) which was common in this patient. CEOT occurs most commonly between 20 to 60 years of age with mean around 40 years. In 113 cases reviewed by Franklin and Pindborg (Franklin et al., 1976) patients ranged from 8 to 92 years of age with mean at 40 years. In 2004, Cicconetti and colleagues reported that tumour more frequently affects adults in the age range of 40 to 60 years with peak incidence in the 5 Th decades with an equal sex distribution (Cicconetti et al., 2004).

This article describes an unusual lesion involving anterior maxillary region in thesixth decade of life. However, the age range of patients with CEOT varies between 8 and 92 years (mean age of 36.9 years) at the time of diagnosis (Kaplan et al., 2001) showed a female predilection of 1.5:1 in 67 cases, with peak age in the fourth and fifth decades, and lesion occurrence in different groups with a slight predilection for Caucasian individuals (Bouckaert et al., 2000). Ninety-four percent of the lesions are central and intraosseous and 6% are extraosseous. CEOT may lead to tooth tipping, rotation, migration, and/or mobility secondary to root resorption. This lesion is often symptomless and discovered on routine radiography. Alternatively it may present symptomatically as a slowgrowing, painless, expansile, bony swelling with cortical bone resorption and finally perforation, as was seen in the case reported. The diagnosis of CEOT is also based on histopathological examination revealing polyhedral neoplastic cells, which have abundant eosinophilic finely granular cytoplasm with nuclear pleomorphism and prominent nucleoli. Most of the cells are arranged in anastomosing sheet like masses. An extracellular eosinophilic homogenous material staining like amyloid is characteristic of this tumour with concentric calcific deposits called Liesigang Ring (Franklin et al., 1976). The case described also depicted calcific foci in abundance with fused amorphous calcified aggregate.

#### Conclusion

Based on history, clinical examination, radiographical and mainly on histopathological diagnosis (the section shows sheets of polyhedral cells with prominent intercellular bridges and calcification in the form of liesegang ring) confirmed it to be a case of calcifying epithelial odontogenic tumour ofextraosseous type.

#### REFERENCES

- Bouckaert, M.M.R., Raubenheimer, E.J., Jacobs, F.J. 2000. Calcifying epithelial odontogenic tumour with intracranial extension: report of a case and review of the literature. Oral *Surg Oral Med Oral Patho Oral Radio Endod*; 90:656-662.
- Cheng, Y.S.L., Wright, J.M., Walstad, W.R., Finn, M.D. 2002 Calcifying epithelial odontogenic tumor showing microscopic features of potential malignant behavior. Oral Surg Oral Med Oral, Pathol Oral Radio Endo 2002; 93:287-295.
- Cicconetti, A., Tallarico, M., Bartoli, A., Ripari, A., Maggiani, F. 2004. Calcifying epithelial odontogenic (Pindborg) tumour: A clinical case. Minerva Stomatol 2004; 53:379-87
- Franklin, C.D., Pindborg, J.J. 1976. The calcifying epithelial odontogenic tumour: a review and analysis of 113 case. *Oral Surg Oral Med Oral Patho.*, 42:753–765. Doi: 10.1016/00304220(76)900980.
- Franklin, C.D., Pindborg, J.J. 1976. The calcifying epithelial odontogenic tumour. A review and analysis of 113 cases. *Oral Surg Oral Med Oral Pathol.*,42:753-65.
- Goode, R.K. 2004. Calcifying epithelial odontogenic tumor. Oral Maxillofacial *Surg Clin North Am*. 16:323–331. Doi: 10.1016/j.coms.2004.03.002.
- Houston, G.D., Fowler, C.B. 1997. Extra osseous calcifying epithelial odontogenic tumors: report of two cases and review of literature. *Oral Surg Oral Med Oral Patho Oral RadioEndo.*, 83:577–583. Doi: 10.1016/S1079-2104(97)90123-2.
- Houston, G.D., Fowler, C.B. 1997. Extraosseous calcifying epithelial odontogenic tumor: report of two cases and review of the literature. *Oral Surg Oral Med Oral Patho Oral Radio Endo* 1997; 83:577-583.
- Kaplan, I., Buchner, A., Calderon, S., Kaffe, I. 2001. Radiological and clinical features of calcifying epithelial odontogenic tumour. *Dentomaxillofacial Radio*; 30:22-28.
- Neville, B.W., Damm, D.D., Allen, C.M. 2001. Odontogenic cyst and tumors. In: Gnepp DR, editor. Diagnostic surgical pathology of the head and neck. 1. USA: W.B. Saunders Company, pp. 633–634.
- Philipsen, H.P., Reichart, P.A. 2000. Calcifying epithelial odontogenic tumour: biological profile based on 181 cases from the literature. *Oral Oncology.*, 36:17-26.
- Reichart, P.A., Philipsen, H.P. 2004. editors. Odontogenic tumors and Allied lesions. London: Quintessence Publishing; pp. 43–59.

\*\*\*\*\*